## The Rapid Developed Ovarian Krukenberg Tumors after Ovarian Hyperstimulation: a Case Report and Discussion

Shu Zhu<sup>1</sup>, Xia Wang<sup>2</sup>, Cong Wang<sup>1</sup>, Meng Zhao<sup>1</sup>, Huihua Dai<sup>1</sup>, and Xiuli wang<sup>3</sup>

June 9, 2020

## Hosted file

manuscript.doc available at https://authorea.com/users/331345/articles/458046-the-rapid-developed-ovarian-krukenberg-tumors-after-ovarian-hyperstimulation-a-case-report-and-discussion



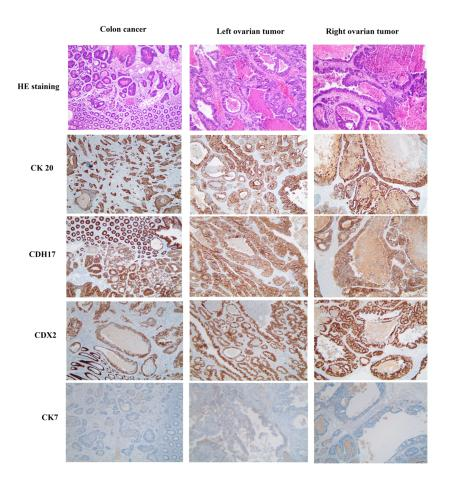

<sup>&</sup>lt;sup>1</sup>Jiangsu Province Hospital and Nanjing Medical University First Affiliated Hospital

<sup>&</sup>lt;sup>2</sup>Nanjing Medical University

<sup>&</sup>lt;sup>3</sup>Affiliation not available