## Acute B-Type Aortic Dissection with Bilateral Lower Limb Ischemia Treated by Castor Stent.

Shi Zepeng $^1$  and He Xuezhi $^2$ 

July 20, 2020

## Abstract

Acute B-type aortic dissection with bilateral lower limb ischemia is classed as the conditions that require emergency intervention. Herein, a 40-year-old male patient with acute B-type dissection is reported. The true cavity of the descending aorta was severely compressed by the false cavity with left iliac artery stenosis and right iliac artery occlusion. After emergency intervention was carried out using the Castor branching aortic stent, the true lumen was re-opened, the blood flow of both lower extremities was restored and the function of distal limb was preserved, thus extending the application for aortic interventional therapy and making emergency interventional therapy safer.

## Hosted file

2.doc available at https://authorea.com/users/344125/articles/470803-acute-b-type-aortic-dissection-with-bilateral-lower-limb-ischemia-treated-by-castor-stent

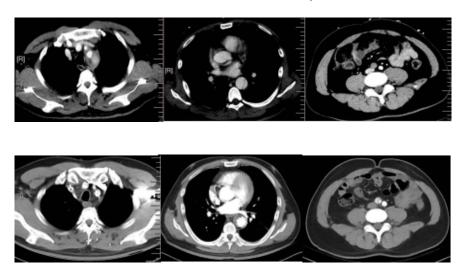

<sup>&</sup>lt;sup>1</sup>Dalian Medical University

<sup>&</sup>lt;sup>2</sup>Dalian Municipal Central Hospital Affiliated of Dalian Medical University

