## Uterine Cervical Involvement of Non-Hodgkin Lymphoma; Rare Cause of Postcoital Bleeding

Ozer Birge<sup>1</sup>, mehmet bakır<sup>2</sup>, Ceyda Karadağ<sup>2</sup>, can dinc<sup>3</sup>, ahmet boduroglu<sup>4</sup>, and tayup simsek<sup>4</sup>

October 22, 2020

## Abstract

Non-Hodgkin's lymphoma of the female genital system is extremely rare. It may be confused with cervix uteri malignancies when being diagnosed.

## Hosted file

main\_manuscript (1).pdf available at https://authorea.com/users/337482/articles/488233-uterine-cervical-involvement-of-non-hodgkin-lymphoma-rare-cause-of-postcoital-bleeding



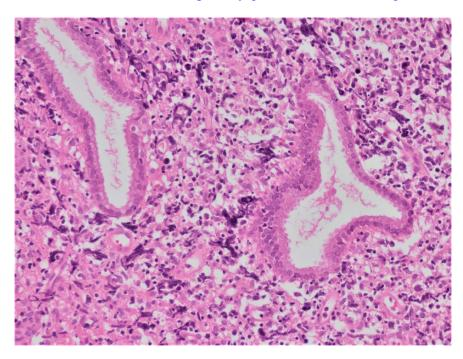

<sup>&</sup>lt;sup>1</sup>Sudan Nyala-Turkey Hospital

<sup>&</sup>lt;sup>2</sup>Affiliation not available

<sup>&</sup>lt;sup>3</sup>Akdeniz Universitesi

<sup>&</sup>lt;sup>4</sup>Akdeniz University Medical School

