

# TAFRO syndrome presenting intrahepatic cholangitis on autopsy

Nishioka Hiroaki<sup>1</sup>, Shogo Nishino<sup>1</sup>, Aisa Yoshizaki<sup>1</sup>, and Shigeo Hara<sup>1</sup>

<sup>1</sup>Kobe City Medical Center General Hospital

November 6, 2020

## Abstract

Elevation of alkaline phosphatase (ALP) is reported to be an abnormal feature in TAFRO syndrome. However, the cause is unknown. Herein, we report a case of TAFRO syndrome showing intrahepatic cholangitis on autopsy, which may be the cause of ALP elevation in TAFRO syndrome.

## Hosted file

CCR2020(Nishioka).pdf available at <https://authorea.com/users/373567/articles/491226-tafro-syndrome-presenting-intrahepatic-cholangitis-on-autopsy>

## Hosted file

Figure1A(Nishioka)EJH2020.pptx available at <https://authorea.com/users/373567/articles/491226-tafro-syndrome-presenting-intrahepatic-cholangitis-on-autopsy>

## Hosted file

Figure1B(Nishioka)EJH2020.pptx available at <https://authorea.com/users/373567/articles/491226-tafro-syndrome-presenting-intrahepatic-cholangitis-on-autopsy>





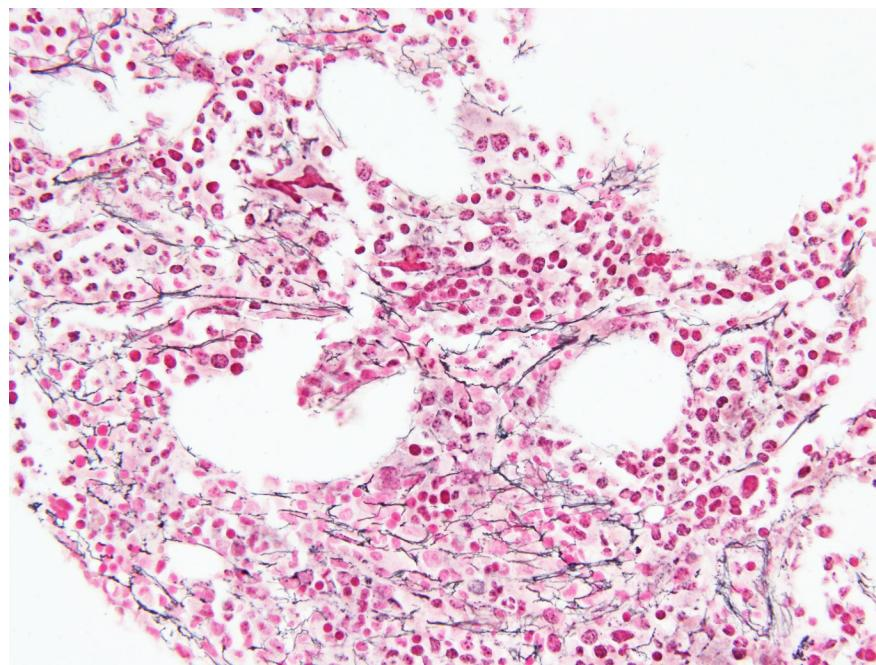

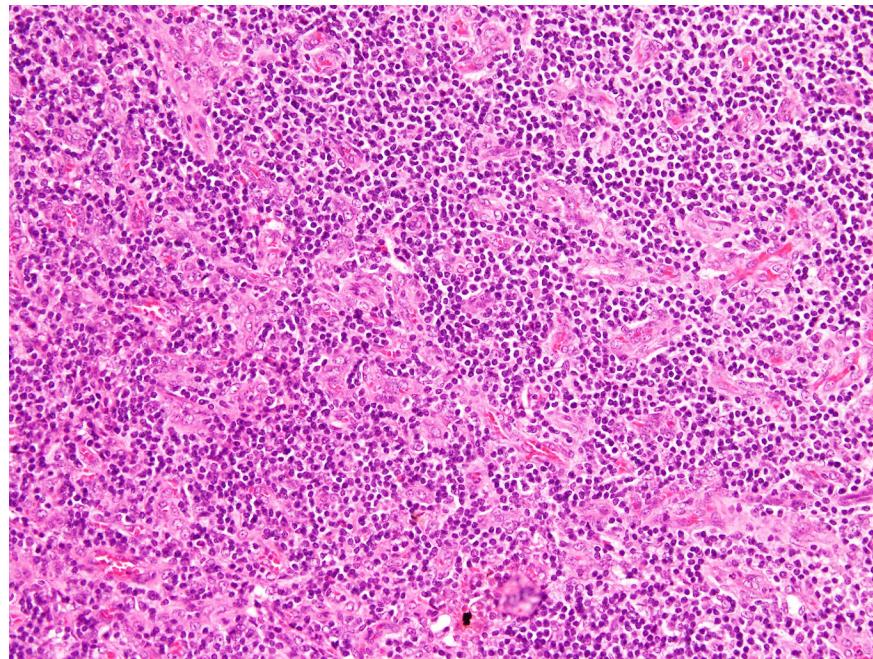

### Hosted file

Figure1E(Nishioka)EJH2020.pptx available at <https://authorea.com/users/373567/articles/491226-tafro-syndrome-presenting-intrahepatic-cholangitis-on-autopsy>

