Comparison of short- and long-axis nerve hydrodissection for carpal tunnel syndrome: A prospective randomized, single-blind trial

Si-Ru Chen[1], Tsung-Yen Ho[1], Yu-Ping Shen[1], Tsung-Ying Li[1], Yu-Chi Su[1], Liang-Cheng Chen[1], and Yung-Tsan Wu[1]

[1]Tri-Service General Hospital

April 15, 2021

Abstract

Introduction This study is to compare the efficacy of two different methods of nerve hydrodissection (HD), called short- and long-axis injection, for patients with mild-to-moderate carpal tunnel syndrome (CTS). Methods Forty-seven patients with mild-to-moderate CTS were enrolled in a prospective, randomized, single-blinded, controlled trial (6 months follow-up). With ultrasound guidance, patients in both groups (short-axis or long-axis groups) were injected with normal saline (5 mL per session). Assessments were performed before and 2 weeks after the injection, as well as at 1, 3, and 6 months post-intervention. The primary outcome measure was the Boston Carpal Tunnel Syndrome Questionnaire (BCTQ) score and secondary outcomes included the cross-sectional area of the median nerve and electrophysiological studies. Results Forty-four patients (21 wrists in the short-axis group and 23 wrists in the long-axis group) completed the study. Compared with the baseline, both groups showed improved BCTQ and cross-sectional area at all follow-up assessments (p<0.05). Moreover, the short-axis group had significant improvements in BCTQ-severity and BCTQ-function 1 month post-injection compared to the long-axis group (p = 0.031 and p = 0.023, respectively). Conclusion Both short- and long-axis HD were effective for patients with mild-to-moderate CTS; however, the short-axis HD conferred relatively better efficacy 1 month after the injection.

Comparison of short- and long-axis nerve hydrodissection for carpal tunnel syndrome: A prospective randomized, single-blind trial

Abstract

Introduction

This study is to compare the efficacy of two different methods of nerve hydrodissection (HD), called short- and long-axis injection, for patients with mild-to-moderate carpal tunnel syndrome (CTS).

Methods

Forty-seven patients with mild-to-moderate CTS were enrolled in a prospective, randomized, single-blinded, controlled trial (6 months follow-up). With ultrasound guidance, patients in both groups (short-axis or long-axis groups) were injected with normal saline (5 mL per session). Assessments were performed before and 2 weeks after the injection, as well as at 1, 3, and 6 months post-intervention. The primary outcome measure was the Boston Carpal Tunnel Syndrome Questionnaire (BCTQ) score and secondary outcomes included the cross-sectional area of the median nerve and electrophysiological studies.

Results

Forty-four patients (21 wrists in the short-axis group and 23 wrists in the long-axis group) completed the study. Compared with the baseline, both groups showed improved BCTQ and cross-sectional area at all

1

follow-up assessments (p<0.05). Moreover, the short-axis group had significant improvements in BCTQ-severity and BCTQ-function 1 month post-injection compared to the long-axis group (p = 0.031 and p = 0.023, respectively).

Conclusion

Both short- and long-axis HD were effective for patients with mild-to-moderate CTS; however, the short-axis HD conferred relatively better efficacy 1 month after the injection.

Keywords: Carpal tunnel syndrome, hydrodissection, short-axis, long-axis

What's already known about this topic?

Nerve hydrodissection is effective for carpal tunnel syndrome.

Currently, the two main methods of hydrodissection (short- and long-axis injection) are broadly applied in clinical practice.

What does this article add?

However, due to inconsistent results from published studies, controversy continues about the optimal strategy between short- and long-axis injection for carpal tunnel syndrome.

This prospective study was the first randomized, single-blind, comparative trial to show that both short- and long-axis hydrodissection were effective for patients with mild-to-moderate carpal tunnel syndrome; however, the short-axis hydrodissection conferred relatively better efficacy 1 month after the injection.

Introduction

Carpal tunnel syndrome (CTS) is the most prevalent peripheral compressive neuropathy.[1] Although the exact pathophysiology remains nebulous, the prevailing theory is that progressive ischemic and strangulation of the median nerve (MN) develop in the high pressure of the intracarpal tunnel.[2, 3]

Nerve hydrodissection (HD), a method used to abridge adhesions by dissecting the anatomic spaces with fluid injection,[4] was recently found to facilitate ultrasound-guided nerve injection for treating entrapment neuropathy.[5-8] The therapeutic rationale is to detach nerve from surrounding compressive tissue, increasing the blood flow, and allowing the nerve impulses to re-pass.[5-8] Research published in 2019 demonstrated the efficacy of HD to treat mild-to-moderate CTS.[9] Despite the positive clinical effects of HD for CTS, whether the injection technique would influence the duration of the HD effect is still unknown.

Currently, the two main methods of ultrasound-guided perineural injection for CTS, short- or long-axis approaches, are broadly applied in clinical practice.[10-13] The method of long-axis injection may directly separate the MN from the flexor retinaculum (FR) with more contact area.[14] In contrast to long-axis injection in which only the FR is hydrodissected from the MN, the operator can simultaneously hydrodissect the FR and subsynovial connective tissue (SSCT) through the short-axis approach. Furthermore, the short-axis approach could provide more accuracy with a lesser incidence of nerve injury because the operator can clearly identify the MN between the FR and SSCT with ultrasound guidance.[15] However, due to inconsistent results from published studies, controversy continues about the optimal strategy between short- and long-axis injection for CTS.[12, 13, 16-18] In our clinical practice, both short- and long-axis injections were effective for HD in patients with CTS. Moreover, we observed that hydrodissecting both the FR and the SSCT seemed to enhance the therapeutic benefits of HD, based on patients' clinical presentations. Thus, we hypothesized that short-axis HD may have equivalent or superior efficacy than long-axis HD for treating CTS. Hence, this trial aimed to compare short- and long-axis approaches in patients with mild-to-moderate CTS.

Materials and Methods

Study design

This prospective, randomized, single-blind controlled study was conducted with the approval of the institutional review board of our institute (No. 2-106-05-042) and was officially listed and accepted at www.ClinicalTrials.gov with the registration number NCT03031041. From January 2017 to August 2019, 50 individuals diagnosed with mild-to-moderate CTS were eligible, and 47 were enrolled in this study. Written informed consent for this trial was received from all the patients. An independent researcher utilized computer-generated randomization (Microsoft Excel) to determine which procedure the patient received. All subjects were block-randomized in a 1:1 ratio.

Both groups underwent one session ultrasound-guided HD with 5 mL of normal saline (NS). Both wrists were allocated to the same group assuming that participants were diagnosed with bilateral CTS and only the most symptomatic side was recorded for analysis. Except for acetaminophen (500 mg, up to 4 g per day), any treatment for CTS was prohibited for 2 weeks before and 6 months after the injection. A research assistant performed regular follow-ups on whether additional therapies were utilized.

Inclusion and exclusion criteria

This study enrolled 20-80-year-old subjects with mild-to-moderate CTS authenticated by electrophysiological study and symptoms for at least 3 months. Symptoms and signs of CTS included: 1) positive Phalen's test or Tinel's sign, 2) decreased sensation with numbness over MN innervated territory of hand, 3) MN innervated thenar muscle weakness or atrophy, and 4) paresthesia, dysesthesia, or pain aggravated by long rest or repeated wrist motion, and relieved by shaking the hand or changing the posture.[6, 19] Exclusion criteria included: 1) a previous history of wrist surgery, polyneuropathy, brachial plexopathy, or thoracic outlet syndrome, 2) systematic infection, 3) pregnancy, or 4) previous steroid injection for CTS.

Electrophysiological study and grades

The patients diagnosed with mild-to-moderate CTS based on the electrophysiological severity grade by Padua et al[20-22] : mild: normal distal motor latency (DML) with abnormal digit/wrist sensory nerve conduction velocity (SNCV); moderate: both digit/wrist SNCV and DML were abnormal; severe: SNCV was absent and DML was abnormal.

Ultrasound-guided short- and long-axis injection (Figure 1)

An independent physician with 7 years of experience performed ultrasound-guided injections with a 10–18-MHz liner-array transducer (MyLab25Gold, Esaote, Genova, Italy).[6] A 25-gauge, 2-inch needle was used, without the administration of a local anesthetic throughout the procedure. At the scaphoid-pisiform level, the MN was observed at the inlet of the carpal tunnel. In the short-axis group, we used 2 mL NS to hydrodissect the MN from the SSCT with an in-plane ulnar approach. A residual 3 mL NS was delivered to detach the MN from the FR (Figure 1a to c). In the long-axis group, a total of 5 mL NS was delivered into the intracarpal canal with an in-plane approach to detach the MN from the FR advancing from the wrist crease to the palm (Figure 1d to f).

Outcome measurements

Another investigator, blinded to the randomization and treatment contents, evaluated all outcome measurements. Assessments were evaluated before injection and at 2 weeks, and 1, 3, and 6 months post-injection. The primary and secondary outcomes were the inter-group differences in mean values of measurements evaluated before injection and at the 6-month follow-up.

Primary outcome

Boston Carpal Tunnel Syndrome Questionnaire (BCTQ)

BCTQ, the most commonly used measurement of CTS symptoms, contains two multi-item scales with a summary score of 0 to 5 for each item; a higher score indicates greater severity. A total of 11 items in the Symptom Severity Scale (SSS) and the 8 questions in the Functional Status Scale (FSS) were used to evaluate the severity of symptoms and functional status, respectively.[23]The minimal clinically important

3

difference (MCID) for SSS and FSS were 8.8 and 4 points, respectively, and the proportion of participants meeting the MCID value was recorded.[24]

Secondary outcome

Cross-sectional area of nerve: The same physician used an electronic caliper to evaluate the cross-sectional area (CSA) of the MN. For reliable results, the patients held their wrists in a neutral position with the palm facing upwards and the fingers in a semi-extended position. The examinations were performed at the proximal inlet of carpal tunnel with the short-axis scan (scaphoid-pisiform level) and where the largest swelling of the MN was identified, as described previously.[6; 19] The ultrasonographic evaluation of the CSA of the MN performed at this level has high sensitivity (89%) and specificity (83%) for the diagnosis of CTS.[25; 26] Measurements were repeated three times and averaged for further analysis.

Electrophysiological study: The same physician performed the examinations to compare the antidromic SNCV and DML of the MN.[6; 7; 27] To survey the SNCV, a stimulator was placed 14 cm proximal to the active electrode where the 2nd interphalangeal joint was recorded. To assess the DML, the active electrode was placed on the abductor pollicis brevis with a stimulator at 8 cm proximal to the active electrode. The cutoff values for MN's SNCV and DML for the diagnosis of CTS using electrophysiological assessment were <3.6 ms and <4.3 ms, respectively.[20-22] We performed each measurement three times overall and averaged these values for a mean SNCV and DML for statistical analysis.[28]

Sample size

We performed a preliminary power analysis to calculate the sample size (G*power 3.1.9.2, UCLA, Los Angeles, CA, USA) in order to compare the intergroup mean values of BCTQ at baseline and 6 months post-injection.[29] At least 46 subjects were required to achieve sufficient power ([1-β] = 0.8· α = 0.05; effect size = 0.85 because no preliminary data were available, we used a large effect size of 0.85).

Data analysis

We used SPSS (IBM Corp. IBM SPSS Statistics for Windows, Version 19.0. Armonk, NY: IBM Corp.) for statistical analysis. A Mann-Whitney U test was used for continuous data and chi-square test/Fisher's exact test was used for categorical data. A Wilcoxon signed-rank and Mann-Whitney U tests were utilized for assessing intra-group and inter-group data at the varying follow-up time points. The 2-way ANOVA was used to test the group by time interaction. Significance was determined as p <0.05.

Results

Forty-four participants completed the study (21 wrists in short-axis and 23 wrists in long-axis groups). Two and one patients withdrew from the study due to personal reasons in the short- and long-axis groups, respectively (Figure 2). No statistically different was found in the demographic and clinical characteristics of the subjects (Table 1).

Compared with baseline, both groups showed improved SSS, FSS, and CSA at all follow-up assessments (p <0.05) (Table 2). SNCV improved at all follow-up assessments, compared to baseline values in both groups; however, the difference was statistically significant only in the long-axis group (p <0.05). The DML result suggested that there was a greater change from baseline at all time points in the long-axis group, which was noticeably, but not significantly, higher at the beginning. However, this change was statistically significant at the 6-month follow-up (p=0.001), while no obvious improvements were observed in the short-axis group (Table 2). A 2-way ANOVA was used to assess whether the overall pattern of change was greater in one group than the other (the group by time interaction). As shown in Table 2, the change was not significant for any of the parameters (p>0.5), except for DML (p=0.049). All measurements did not show significant differences between both groups, except between the 1-month SSS and FSS (short-axis > long-axis group; p = 0.031 and 0.023, respectively) (Table 2 and Figure 3). We observed a tendency towards improvement in the electrophysiological study (long-axis > short-axis groups) and CSA (short-axis > long-axis groups) at all follow-up time points (Table 2).

4

Although the proportion of patients who met the MCID value of the SSS and FSS scores was higher in the short-axis group than in the long-axis group at all follow-up time points, except for FSS at the 2-week follow-up; however, their intergroup difference was not statistically significant (Table 3). No patients showed obvious complications or adverse effects throughout the study. All patients denied additional medication administration or other treatments throughout the study.

Discussion

This prospective study show that both short- and long-axis injections were beneficial for mild-to-moderate CTS. Furthermore, the short-axis group exhibited a notable reduction in symptoms and disability at 1 month post-injection compared to the long-axis group. Although large improvements in SSS and FSS scores and tendency towards improvement in CSA at most follow-up time points between both groups (short-axis > long-axis group), the difference of BCTQ was not greater than the MCID value and the proportion of patients who met the MCID value of BCTQ between groups; moreover, this difference was not statistically significant. Moreover, the significant improvement from baseline for SNCV and DML was only observed in the long-axis group, and the 2-way ANOVA showed that this difference was significant for DML (p=0.049). Thus, their clinical significance remains uncertain, further studies with a larger sample size are therefore needed to obtain conclusive results.

Studies reported that elevated pressure resulting from an inflamed swollen FR and SSCT could cause MN compression and impaired nerve conduction function.[30-32] Even without a substantiated mechanism of HD, the release produced by HD could unleash the trapped nerve and improve gliding resistance. MN remobilization could initiate nerve kinematics rejuvenation, blood flow reperfusion, and nerve re-conduction with the possible downstream effect of nerve regeneration.[5-7] Indeed, published research revealed that single HD with 5 mL NS could induce a therapeutic effect for at least 3 to 6 months for mild-to-moderate CTS, which may result from an initial mechanical HD effect with the following possible effect of nerve regeneration.[9] In our study, we only recorded the CSA of MN using ultrasonography without measuring other parameters such as, enlarged fascicles, echogenicity of the fascicular pattern, or hyperemia using Doppler ultrasound. Therefore, future studies evaluating above ultrasonographic parameters to further understand the mechanism and therapeutic effects of HD are encouraged.

Although various ultrasound guided-injection techniques for CTS have been advancing for decades, earlier studies have shown inconclusive results for their comparative effectiveness.[12, 13; 16-18]Smith et al[15] announced that the in-plane short-axis injection combines the benefits of viewing the entire MN and needle presentation with better precision and neurovascular injury prevention. Lee et al[12] revealed the in-plane short-axis approach above and below MN was better compared to the out-of-plane short-axis approach only above MN. Rayegani et al[17] demonstrated that the in-plane long-axis approach merely above the MN showed a slightly greater decline in CSA than the in-plane short-axis approach merely below the MN, although no significant intergroup difference was observed.

The possible reasons for the divergence of effectiveness in the aforementioned studies are outlined below. These studies used corticosteroid ± lidocaine injection, which has a strong anti-inflammatory effect and reduces the pressure of the carpal tunnel for symptom relief. The pharmacological effect of the corticosteroid would have a greater impact on the results than the effect of HD, regardless of the method of injection because these studies only used 1-2 mL of injectate, which may have been insufficient to induce HD effect.[33] In contrast to the above studies, this study only used NS, so that the mechanical effects of HD alone could be assessed, without any additional pharmacological effects. Hence, the different HD methods in our study are the cause of the different outcomes.

Compared to the short-axis approach, the long-axis injection barely contributes to decreasing adhesion and gliding resistance between the SSCT and MN, although it is supposed to increase the contact area between the FR and the MN via HD. Even though Nwawka et al[34] showed that the injectate reached 50% and 100% of the MN's circumferential coverage when dissected below and above the MN, respectively, we found more volume distribution between the SSCT and MN (short-axis > long-axis group) (Figure 4). We hypothesize

5

that the intergroup difference might be a result of a greater HD effect between the SSCT and MN, because the adhesion and gliding resistance in these areas contribute to the prominent symptoms of CTS. Although insufficient HD from the proximal-to-distal carpal tunnel via a short-axis injection may be concerning, the following ultrasonography showed complete HD throughout the proximal-to-distal carpal tunnel when using 5 ml of NS (Figure 4c).

The short duration difference (BCTQ scores at 1 month post-injection) between groups may be due to only a single prescribed HD of 5 mL NS. Wu et al[9] used 5 mL NS single HD similar to our short-axis approach and observed a significant improvement in the SSS on the 2nd and 3rd months and CSA through the 1st to 6th months compared with the placebo group for mild-to-moderate CTS. Compared to Wu's study, both groups of our study received the exact HD with the same injection volume. Hence, the short-duration difference between the groups did not extend beyond our prediction. Further studies are encouraged to compare the short- and long-axis approaches with multiple injections as we believe that the intergroup difference would extend for a longer duration. On the contrary, only the long-axis group showed significant improvement of SNCV and DML. These findings could be partially explained because some studies have shown that electrophysiological assessment has limitations in predicting CTS outcomes.[19, 35-37] Although only one-month therapeutic difference was observed after single HD, which may limit its clinical applicability, this study is the first trial to investigate the two different techniques of HD without additional pharmacological effect. Our results make it worthwhile to conduct further research to understand the effects of short and long- axis injections.

Other effectiveness, safety concerns should also be discussed. Previous research advocated that a short-axis scan is superior to a long-axis scan considering that the ultrasound image may be confused as swollen nerve fascicles, muscles, and inflamed tendons in the same plane of the long-axis scan; raising concerns of nerve trauma due to long-axis injection (Figure 1e).[38] Furthermore, the short-axis approach benefits from faster learning with better accuracy of the injection because the operator has better flexible control of the needle from the initial penetration site to the MN which could contribute to injection precision as compared to the long-axis approach (Figure 1).[12, 15, 39] Hence, it offers a lower risk of nerve injury with a parallel needle approach to the oval-shaped MN that clearly visualizes the whole needle and neurovascular tissue. As both short- and long-axis HD were effective based on our results, the intervention choice would depend on the operator's preference. We advocate performing an in-plane short-axis intervention above and below the MN, especially for beginners, as this has the advantage of being safer, easier to learn, and potentially more effective for HD compared to the long-axis approach. There are still some concerns regarding a priori bias towards the short-axis approach and further studies are needed to survey this issue.

Our research has a few limitations. First, studies should assess larger patient population to validate our results. Second, our study does not address the needle placebo effect due to the lack of a sham group; hence, the true effect of HD maybe overestimated. Third, this study did not completely exclude patients with a possible double crush syndrome that could contribute to median neuropathy at the carpal tunnel, and therefore, may have undermined the effect of HD. Fourth, a 6-month follow-up is relatively short and inadequate for comparison with other proven treatment options for CTS. At least a one-year follow-up would be desirable in future research. Final, although no significant intergroup difference was found in the mean value of DML at each time point, the 2-way ANOVA showed that the DML was significantly higher in the long-axis group compared to the short-axis group. Between-group comparison of the mean value may have a larger standard error than comparison of mean change from the baseline; hence, a larger standard error would result in an insignificant difference. Further studies are recommended to compare the mean difference between the groups.

Conclusions

The results of this study suggest that both short- and long-axis HD were effective for patients with mild-to-moderate CTS and the short-axis approach maybe more effective and safer than the long-axis injection. Further studies with larger sample sizes and long-term follow-up are required in the future.

Disclosure

The authors declared no potential conflicts of interest.

References

1. Jerosch-Herold C, Houghton J, Blake J, et al. Association of psychological distress, quality of life and costs with carpal tunnel syndrome severity: a cross-sectional analysis of the PALMS cohort. BMJ open 2017; 7:e017732.

2. Atroshi I, Gummesson C, Johnsson R, et al. [Prevalence for clinically proved carpal tunnel syndrome is 4 percent]. Lakartidningen 2000; 97:1668-1670.

3. Bland JD, Rudolfer SM. 2003. Clinical surveillance of carpal tunnel syndrome in two areas of the United Kingdom, J Neurol Neurosurg Psychiatry 1991-2001; 74:1674-1679.

4. Lee SJ, Choyke LT, Locklin JK, et al. Use of hydrodissection to prevent nerve and muscular damage during radiofrequency ablation of kidney tumors. J Vasc Interv Radiol 2006; 17:1967-1969.

5. Cass SP. Ultrasound-Guided Nerve Hydrodissection: What is it? A Review of the Literature. Curr Sports Med Rep 2016; 15:20-22.

6. Wu YT, Ho TY, Chou YC, et al. Six-month efficacy of platelet-rich plasma for carpal tunnel syndrome: A prospective randomized, single-blind controlled trial. Sci Rep 2017; 7:94.

7. Wu YT, Ho TY, Chou YC, et al. Six-month Efficacy of Perineural Dextrose for Carpal Tunnel Syndrome: A Prospective, Randomized, Double-Blind, Controlled Trial. Mayo Clin Proc 2017; 92:1179-1189.

8. Lam SKH, Reeves KD, Cheng AL. Transition from Deep Regional Blocks toward Deep Nerve Hydrodissection in the Upper Body and Torso: Method Description and Results from a Retrospective Chart Review of the Analgesic Effect of 5% Dextrose Water as the Primary Hydrodissection Injectate to Enhance Safety. BioMed research international 2017; 7920438.

9. Wu YT, Chen SR, Li TY, et al. Nerve hydrodissection for carpal tunnel syndrome: A prospective, randomized, double-blind, controlled trial. Muscle & nerve 2019; 59:174-180.

10. Eslamian F, Eftekharsadat B, Babaei-Ghazani A, et al. A Randomized Prospective Comparison of Ultrasound-Guided and Landmark-Guided Steroid Injections for Carpal Tunnel Syndrome. J Clin Neurophysiol 2017; 34:107-113.

11. Ustun N, Tok F, Yagz AE, et al. Ultrasound-guided vs. blind steroid injections in carpal tunnel syndrome: A single-blind randomized prospective study. Am J Phys Med Rehabil 2013; 92:999-1004.

12. Lee JY, Park Y, Park KD, et al. Effectiveness of ultrasound-guided carpal tunnel injection using in-plane ulnar approach: a prospective, randomized, single-blinded study. Medicine (Baltimore) 2014; 93:e350.

13. Hong JP, Lew HL, Lee CH, et al. Ultrasound-Guided Injection for the Treatment of Carpal Tunnel Syndrome. Am J Phys Med Rehabil 2015; 94:e119-120.

14. Chappell CD, Beckman JP, Baird BC, et al. Ultrasound (US) Changes in the Median Nerve Cross-Sectional Area After Microinvasive US-Guided Carpal Tunnel Release. Journal of ultrasound in medicine : official journal of the American Institute of Ultrasound in Medicine 2020; 39:693-702.

15. Smith J, Wisniewski SJ, Finnoff JT, et al. Sonographically guided carpal tunnel injections: the ulnar approach. J Ultrasound Med 2008; 27:1485-1490.

16. Babaei-Ghazani A, Nikbakht N, Forogh B, et al. Comparison Between Effectiveness of Ultrasound-Guided Corticosteroid Injection Above Versus Below the Median Nerve in Mild to Moderate Carpal Tunnel Syndrome: A Randomized Controlled Trial. Am J Phys Med Rehabil 2018.; 97:407-413.

17. Rayegani SM, Raeissadat SA, Ahmadi-Dastgerdi M, et al. Comparing The Efficacy Of Local Triamcinolone Injection In Carpal Tunnel Syndrome Using Three Different Approaches with or without Ultrasound Guidance. J Pain Res 2019; 12:2951-2958.

18. Chen PC, Chuang CH, Tu YK, et al. A Bayesian network meta-analysis: Comparing the clinical effectiveness of local corticosteroid injections using different treatment strategies for carpal tunnel syndrome. BMC Musculoskelet Disord 2015; 16:363.

19. Wu YT, Ke MJ, Chou YC, et al. Effect of radial shock wave therapy for carpal tunnel syndrome: A prospective randomized, double-blind, placebo-controlled trial. J Orthop Res 2016; 34:977-984.

20. Rossi S, Giannini F, Passero S, et al. Sensory neural conduction of median nerve from digits and palm stimulation in carpal tunnel syndrome. Electroencephalogr Clin Neurophysiol 1994; 93:330-334.

21. Padua L, Lo Monaco M, Valente EM, et al. A useful electrophysiologic parameter for diagnosis of carpal tunnel syndrome. Muscle & nerve 1996; 19:48-53.

22. Padua L, LoMonaco M, Gregori B, et al. Neurophysiological classification and sensitivity in 500 carpal tunnel syndrome hands. Acta Neurol Scand 1997; 96:211-217.

23. Levine DW, Simmons BP, Koris MJ, et al. A self-administered questionnaire for the assessment of severity of symptoms and functional status in carpal tunnel syndrome. The Journal of bone and joint surgery American volume 1993; 75:1585-1592.

24. Leite JC, Jerosch-Herold C, Song F. A systematic review of the psychometric properties of the Boston Carpal Tunnel Questionnaire. BMC musculoskeletal disorders 2006; 7:78.

25. Wong SM, Griffith JF, Hui AC, et al. Discriminatory sonographic criteria for the diagnosis of carpal tunnel syndrome. Arthritis Rheum 2002; 46:1914-1921.

26. El Miedany YM, Aty SA, Ashour S. Ultrasonography versus nerve conduction study in patients with carpal tunnel syndrome: substantive or complementary tests? Rheumatology (Oxford, England) 2004; 43:887-895.

27. Jablecki CK, Andary MT, So YT, et al. Literature review of the usefulness of nerve conduction studies and electromyography for the evaluation of patients with carpal tunnel syndrome. AAEM Quality Assurance Committee. Muscle & nerve 1993; 16:1392-1414.

28. Wu YT, Ke MJ, Ho TY, et al. Randomized double-blinded clinical trial of 5% dextrose versus triamcinolone injection for carpal tunnel syndrome patients. Ann Neurol 2018; 84:601-610.

29. Faul F, Erdfelder E, Lang AG, et al. G*Power 3: a flexible statistical power analysis program for the social, behavioral, and biomedical sciences. Behavior research methods 2007; 39:175-191.

30. Ettema AM, Amadio PC, Zhao C, et al. A histological and immunohistochemical study of the subsynovial connective tissue in idiopathic carpal tunnel syndrome. The Journal of bone and joint surgery American volume 2004; 86-A:1458-1466.

31. Tat J, Wilson KE, Keir PJ. Pathological changes in the subsynovial connective tissue increase with self-reported carpal tunnel syndrome symptoms. Clin Biomech (Bristol, Avon) 2015; 30:360-365.

32. Bland JDP. Hydrodissection for treatment of carpal tunnel syndrome. Muscle & nerve 2018; 57:4-5.

33. Stark H, Amirfeyz R. Cochrane corner: local corticosteroid injection for carpal tunnel syndrome. J Hand Surg Eur Vol 2013; 38:911-914.

34. Nwawka OK, Miller TT, Jawetz ST, et al. Ultrasound-guided perineural injection for nerve blockade: Does a single-sided injection produce circumferential nerve coverage? J Clin Ultrasound 2016; 44:465-469.

35. Unglaub F, Wolf E, Goldbach C, et al. Subjective and functional outcome after revision surgery in carpal tunnel syndrome. Arch Orthop Trauma Surg 2008; 128:931-936.

36. Chen LC, Ho CW, Sun CH, et al. Ultrasound-Guided Pulsed Radiofrequency for Carpal Tunnel Syndrome: A Single-Blinded Randomized Controlled Study. PloS one 2015; 10:e0129918.

37. Manente G, Torrieri F, Di Blasio F, et al. An innovative hand brace for carpal tunnel syndrome: a randomized controlled trial. Muscle Nerve 2001; 24:1020-1025.

38. Martinoli C, Bianchi S, Dahmane M, et al. Ultrasound of tendons and nerves. Eur Radiol 2002; 12:44-55.

39. Ata AM, Sahin Onat S, Kara M, et al. Ultrasound-Guided Injection of Carpal Tunnel: Do You Mind the Retinaculum? Am J Phys Med Rehabil 2016; 95:e22.

Table 1. Baseline demographic and clinical characteristics of study participants.

	Short-axis group (n=21)	Long-axis group (n=23)	[a]p value
Gender, n (%)			0.449
Female	16 (76.2)	20 (87.0)	
Male	5 (23.8)	3 (13.0)	
Age (year) ± SD (range)	57.7 ± 12.5 (34-78)	59.5 ± 9.9 (32-77)	0.698
BH (cm) ± SD (range)	160.7 ± 5.7 (148-170)	156.9 ± 8.2 (143.5-173)	0.133
BW (kg) ± SD (range)	61.6 ± 7.8 (51-76)	64.3 ± 12.5 (45-87)	0.465
DM (%)	2 (9.5)	5 (21.7)	0.416
Hypertension (%)	11 (52.4)	6 (26.1)	0.074
Handedness, n (%)			0.948
Right	20 (95.2)	22 (95.7)	
Left	1 (4.8)	1 (4.3)	
Lesion site, n (%)			0.570
Left	10 (47.6)	9 (39.1)	
Right	11 (52.4)	14 (60.9)	
Padua classification			0.592
Mild	8 (38.1)	7 (30.4)	
Moderate	13 (61.9)	16 (69.6)	
Duration (month) ± SD (range)	29.9 ± 18.4 (3-60)	22.7 ± 26.2 (3-96)	0.084
SSS (SD)	25.5 ± 6.7	25.6 ± 6.4	0.981
FSS (SD)	16.8 ± 2.7	18.2 ± 3.7	0.228
SNCV (m/s) (SD)	35.0 ± 4.1	33.3 ± 6.4	0.934
DML (ms) (SD)	4.5 ± 0.5	5.1 ± 1.7	0.533
CSA (mm^2) (SD)	12.4 ± 2.4	12.8 ± 3.7	0.777

BH=Body height; BW=Body weight; DM=Diabetes mellitus; SD=Standard deviation; SSS=Symptom severity scale; FSS=Functional status scale; SNCV=Sensory nerve conduction velocity; DML=Distal motor latency; CSA=Cross-sectional area.

[a] Mann-Whitney U Test, Chi-square test or Fishers exact test

Table 2. Comparison of changes of BCTQ, electrophysiological study and CSA between both groups.

	Short-axis group (n=21) Mean ± SE Mean difference ± SE	Short-axis group (n=21) Mean ± SE Mean difference ± SE	[a]P value	Long-axis group (n=23) Mean ± SE Mean difference ± SE	Long-axis group (n=23) Mean ± SE Mean difference ± SE	[a]P value	[b]P value
SSS baseline	25.5 ± 1.5			25.6 ± 1.3			0.981
Week 2	21.0 ± 1.3	-4.5 ± 1.1	0.001	22.2 ± 1.2	-3.4 ± 1.0	0.004	0.470
Month 1	18.6 ± 0.9	-6.9 ± 1.1	<0.001	20.9 ± 0.8	-4.7 ± 1.1	0.001	0.031
Month 3	14.7 ± 0.7	-10.8 ± 1.5	<0.001	16.3 ± 0.8	-9.3 ± 1.1	<0.001	0.110
Month 6	15.7 ± 1.1	-9.8 ± 1.3	<0.001	16.4 ± 1.3	-9.2 ± 1.5	<0.001	0.776
FSS baseline	16.8 ± 0.6			18.2 ± 0.8			0.228
Week 2	15.6 ± 0.6	-1.1 ± 0.5	0.036	16.5 ± 0.7	-1.7 ± 0.6	0.017	0.237
Month 1	13.9 ± 0.4	-2.9 ± 0.8	0.003	15.8 ± 0.6	-2.4 ± 0.8	0.006	0.023
Month 3	11.9 ± 0.6	-4.9 ± 0.7	<0.001	13.2 ± 0.7	-5.0 ± 0.9	<0.001	0.281
Month 6	11.9 ± 0.8	-4.9 ± 0.8	<0.001	12.5 ± 0.8	-5.7 ± 1.0	<0.001	0.476
SNCV baseline	35.0 ± 0.9			33.3 ± 1.3			0.934
Month 1	35.6 ± 0.9	0.7 ± 0.3	0.087	34.2 ± 1.3	0.9 ± 0.5	0.035	0.991
Month 3	35.6 ± 1.1	0.7 ± 0.4	0.094	34.6 ± 1.3	1.3 ± 0.5	0.020	0.715
Month 6	36.0 ± 1.1	1.0 ± 0.6	0.120	35.0 ± 1.3	1.7 ± 0.5	0.005	0.787
DML baseline	4.5 ± 0.1			5.1 ± 0.4			0.533
Month 1	4.4 ± 0.1	-0.1 ± 0.1	0.452	4.9 ± 0.3	-0.3 ± 0.2	0.124	0.346
Month 3	4.5 ± 0.1	0.0 ± 0.1	0.664	4.8 ± 0.3	-0.3 ± 0.2	0.067	0.805
Month 6	4.4 ± 0.1	-0.1 ± 0.1	0.571	4.6 ± 0.3	-0.5 ± 0.1	0.001	0.981
CSA baseline	12.4 ± 0.5			12.8 ± 0.8			0.777
Month 1	11.1 ± 0.5	-1.4 ± 0.2	<0.001	11.6 ± 0.8	-1.2 ± 0.4	0.005	0.869
Month 3	10.6 ± 0.5	-1.8 ± 0.2	<0.001	11.4 ± 0.8	-1.4 ± 0.3	0.001	0.869
Month 6	10.3 ± 0.4	-2.1 ± 0.3	<0.001	11.2 ± 0.7	-1.6 ± 0.4	0.001	0.517

SSS=Symptom severity scale; FSS=Functional status scale; SNCV (m/s)=Sensory nerve conduction velocity; DML (ms)=Distal motor latency; CSA (mm2)=Cross-sectional area; SE=Standard error.

[a]Wilcoxon Signed Ranks Test (comparison with baseline, intragroup), [b]Mann-Whitney U Test (mean, intergroup).

The 2-way ANOVA was used to test the group by time interaction, the p-value was 0.661, 0.749, 0.709, 0.049 and 0.537 for SSS, FSS, SNCV, DML and CSA, respectively.

Table 3. Proportion of patients meeting MCID of BCTQ between grpoups

SSS   SSS
    Week 2
    Month 1

Table 3. Proportion of patients meeting MCID of BCTQ between grpoups

	Month 3
	Month 6
FSS	FSS
	Week 2
	Month 1
	Month 3
	Month 6

MCID=minimal clinically important difference; SSS=Symptom severity scale; FSS=Functional status scale p value f

Figure legends

Figure 1. Ultrasound-guided injection image (left: short-axis injection; right: long-axis injection). (a) The position of in-plane short-axis injection at proximal inlet of the carpal tunnel. (b) The short-axis view shows that the MN separated from the subsynovial connective tissue (arrowheads) via hydrodissection (HD) (*: Injectate). (c) The short-axis view shows that the MN was separated from the flexor retinaculum (FR) (arrows) via HD (*). (d) The position of the in-plane long-axis injection advancing from the wrist crease to the palm. (e) The long-axis view shows swollen nerve fascicles, FR (arrows), and inflamed tendons in the same plane. (f) The long-axis view shows that the MN separated from the FR (arrows) via HD.

MN: median nerve; FDS: flexor digitorum superficialis; FDP: flexor digitorum profundus.
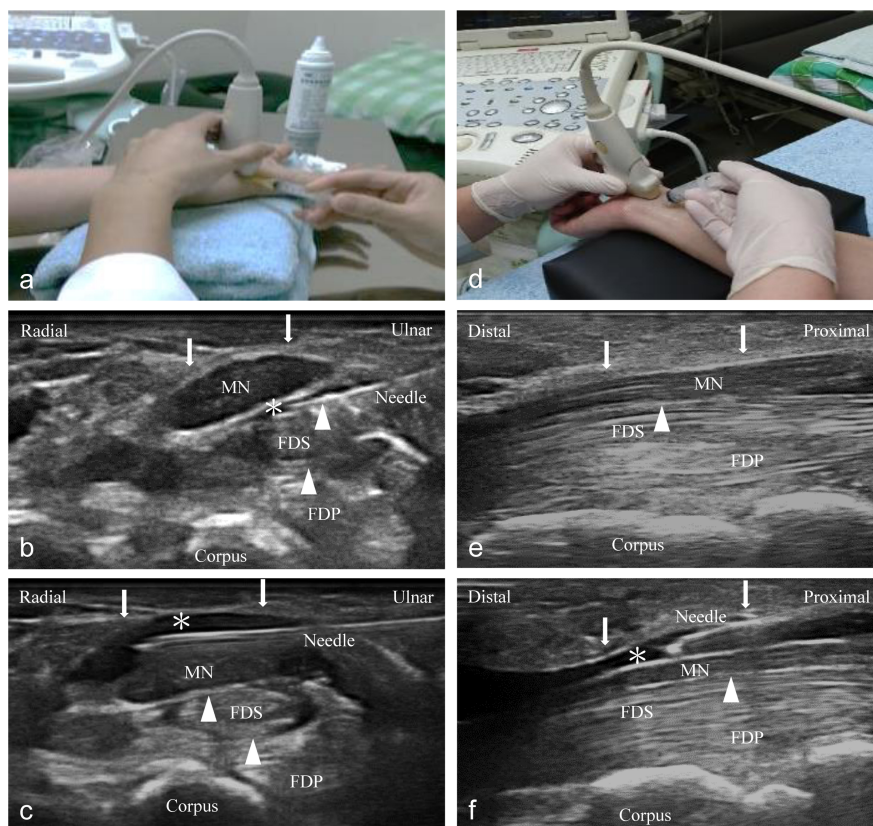
Figure 2. Study flow diagram.

Figure 3. The mean scores of SSS and FSS in both groups at each follow-up time point (mean ± standard error). The result showed a significant reduction of SSS and FSS at 1 month post-injection between groups (short-axis > long-axis group).

SSS = symptom severity scale; FSS = functional status scale

*p <0.05; Mann-Whitney U test.

Figure 4. Follow-up ultrasonography imaging after injection (left: short-axis group; right: long-axis group). (a) The position of the short-axis scan at the proximal inlet of the carpal tunnel. The injectate (*) can be observed between the median nerve (MN), flexor retinaculum (FR) (arrows), and subsynovial connective tissue (SSCT) (arrowheads) in the short-axis scan (b) and long-axis scan (c). (d) The position of the long-axis scan from the wrist crease to the palm. The injectate (*) can be observed between the MN, FR (arrows), and SSCT (arrowheads) in short-axis scan (e) and long-axis scan (f). Both, the short- and long-axis scans show more injectate (*) between the MN and SSCT in the short-axis group compared to the long-axis group.

MN: median nerve; SSCT: subsynovial connective tissue; FDS: flexor digitorum superficialis.

C O N S O R T
TRANSPARENT REPORTING of TRIALS

CONSORT 2010 Flow Diagram

Enrollment

```
Assessed for eligibility (n=50)
```

```
Excluded (n=3)
    Denied participation (n=3)
```

```
Randomized (n=47)
```

Allocation

```
Allocated to short-axis group (n=23)
 ♦ Treated wrists (25)
```

```
Allocated to long-axis group (n=24)
 ♦ Treated wrists (25)
```

Follow-Up

```
2 missed follow-up visit
```

```
1 missed follow-up visit
```

Analysis

```
Analysed wrists (n=21)
 ♦Excluded from analysis (n=2)
```

```
Analysed wrists (n=23)
 ♦Excluded from analysis (n=1)
```